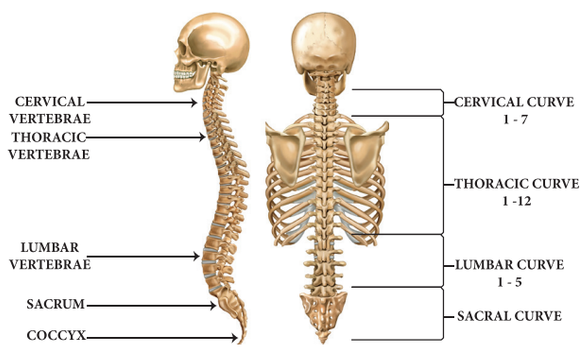
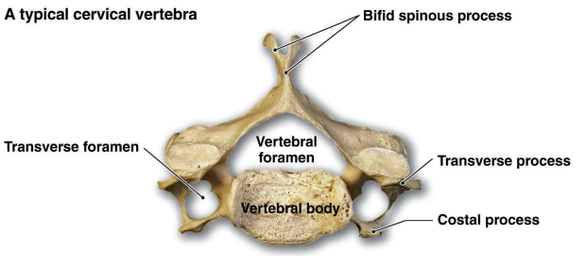
Facial skeleton (bones)

a. Nasal bones – 2	Which form the bridge of the nose
b. Lacrimal bones – 2	Near the eyes, which contain tear ducts
c. Cheek bones – 2	Otherwise called zycomatic bones
d. Palatebones – 2	Which join with the upper jaw bones
e. Curled bones – 2	One in each side of the wall of the nose
f. Vomer bone – 1	Helps to form the nasal septum
g. lower jaw – 1	Which forms the Mandible. Only the lower jaw can be moved during chewing (mastication)
h. Upper jaw – 2	Which form the projections on the inner sides of the nasal cavity

7.6 VERTEBRAL COLUMN





Spine or backbone is the central part of the skeleton. It supports the head and encloses the spinal cord. It consists of 33 regular bones called 'vertebrae'

The parts of the vertebral column

a. Cervical vertebrae – 7	This is in the neck region. The first two bones called atlas and axis are important for nodding and turning the head.
b. Thoracic vertebrae – 12	Forming the back position of the thoracic cavity
c. Lumbar vertebrae – 5	Found in the waist region. These are big and strong for giving support
d. Sacral vertebrae – 5	Fused together to form the sacrum
e. Coccygeal – 4	Fusing to form the coccyx which forms the tail end of the vertebral column.

The sacrum and the coccyx are called fixed vertebrae and the others are called movable vertebrae

Nursing-Voc_Practical_Unit 7.indd 295 23-02-2019 3.19.11 PM